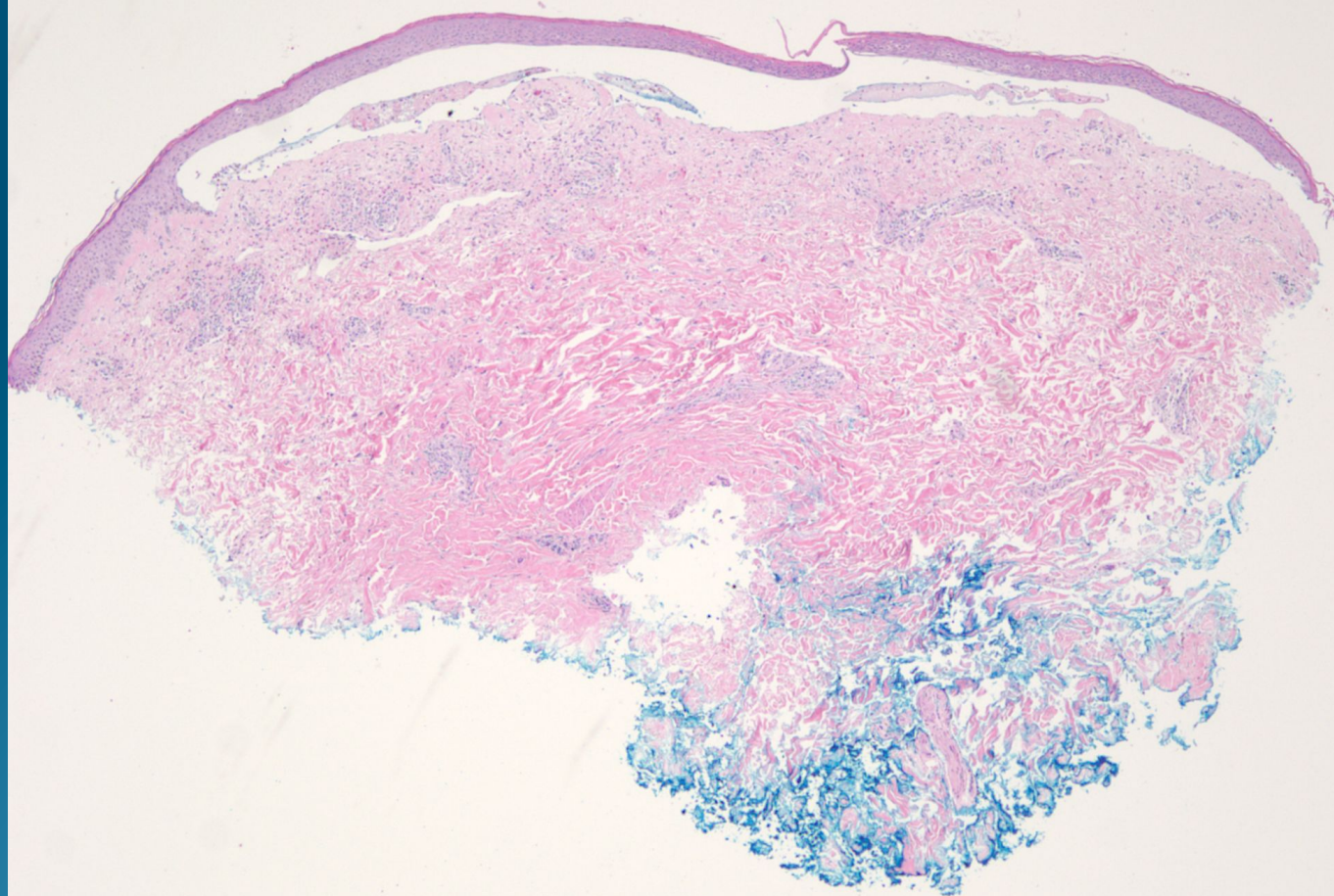
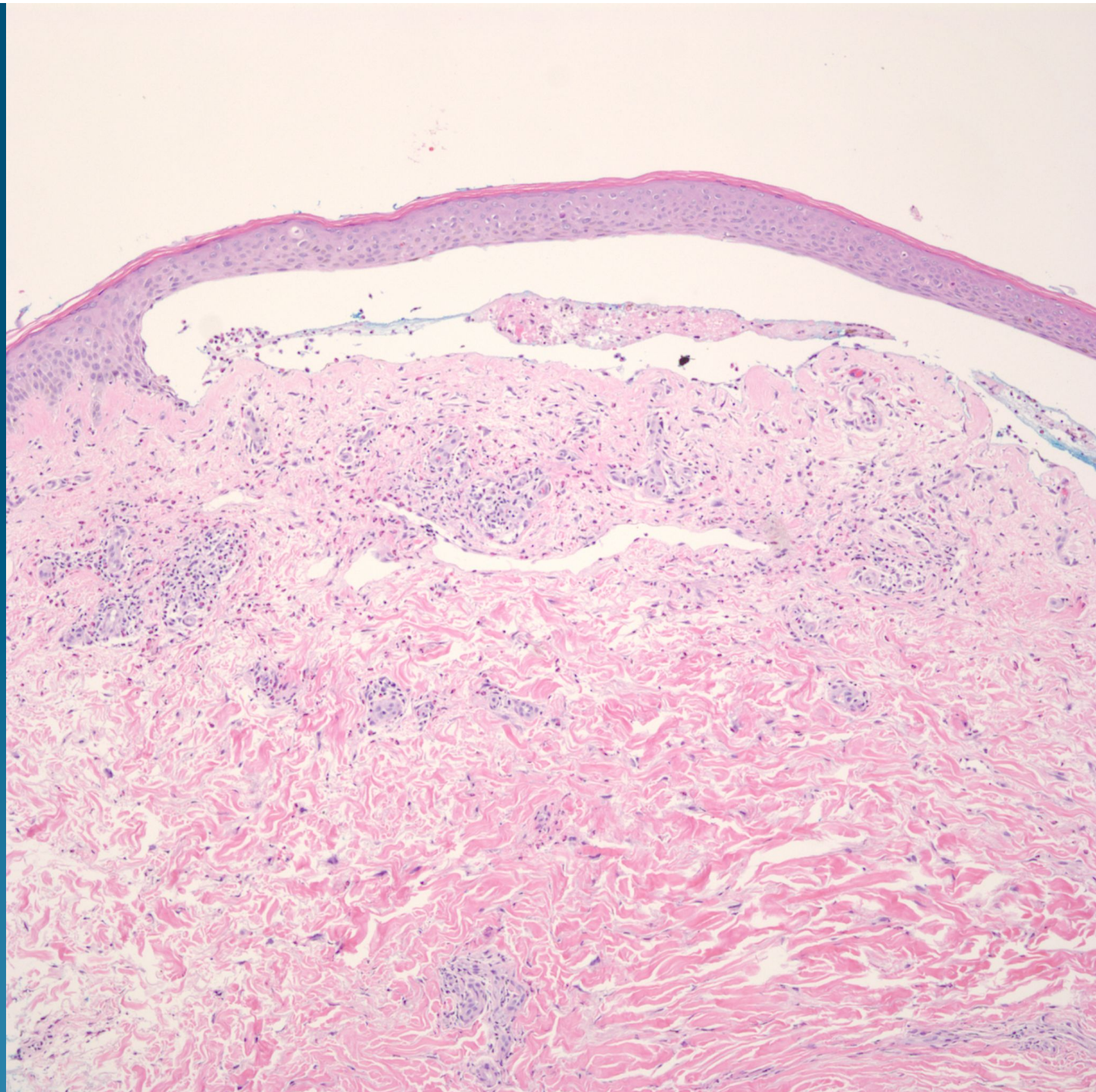
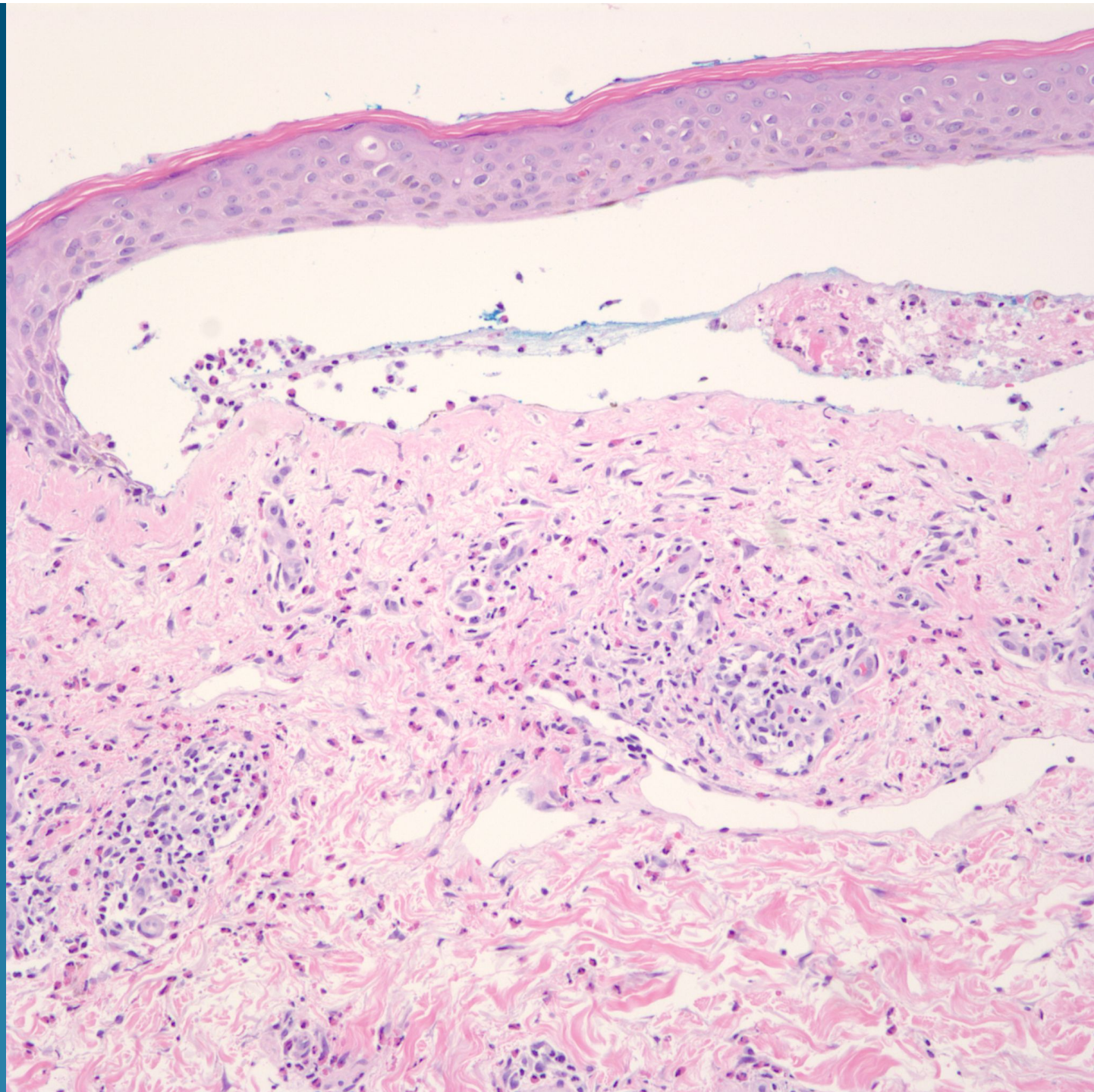
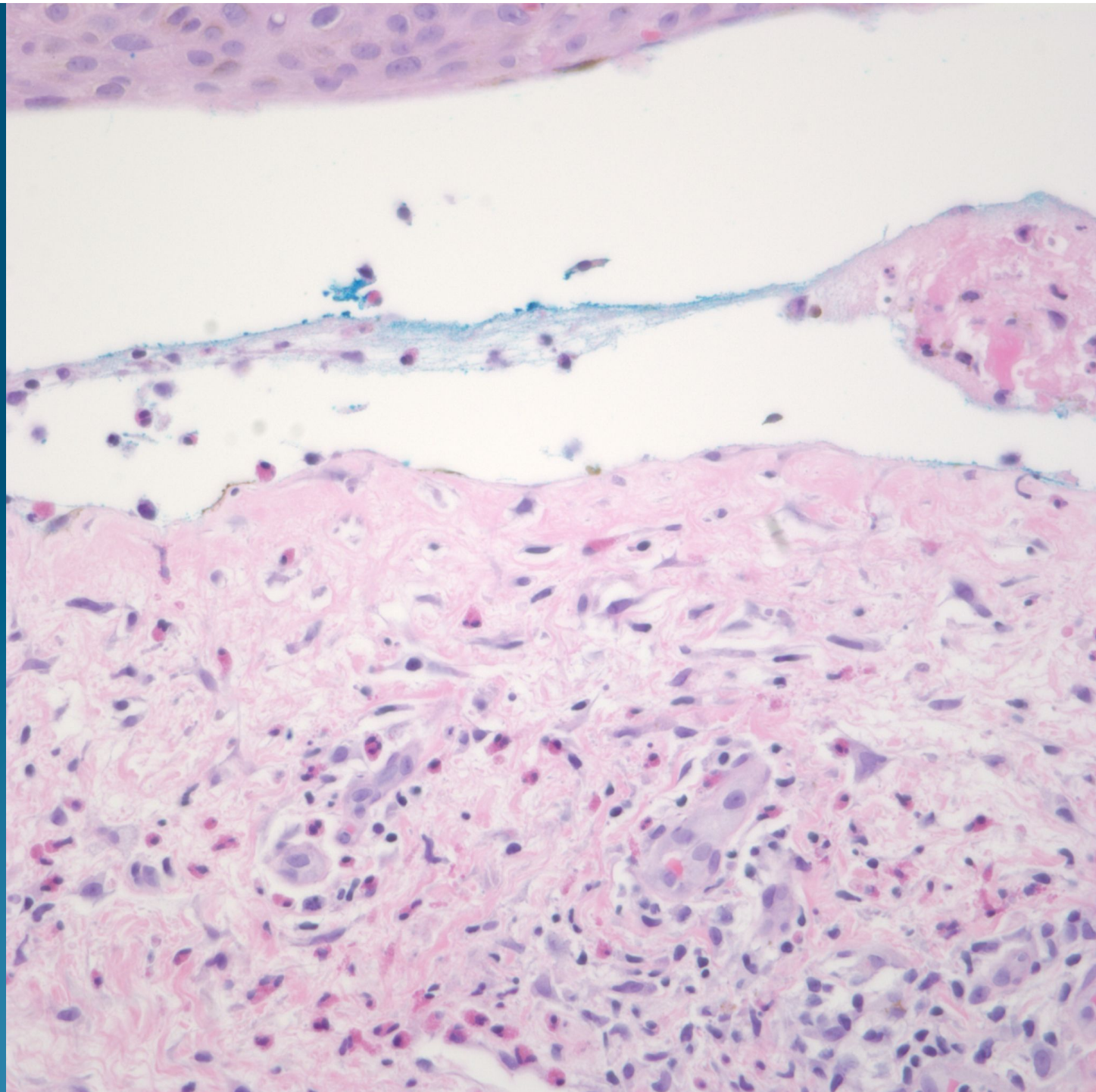








What is the best diagnosis?

- A. Porphyria cutanea tarda
- B. Bullous pemphigoid
- C. Pemphigus vulgaris
- D. Pemphigus foliaceus
- E. Bullous mastocytosis

Bullous pemphigoid

Pearls



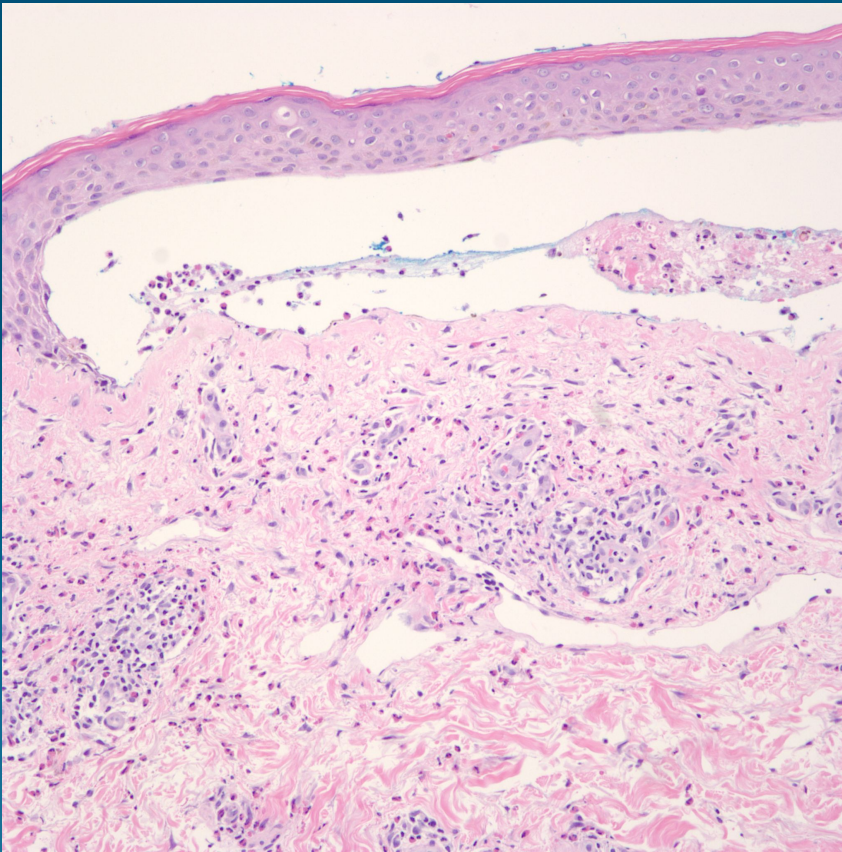

- Subepidermal bulla with eosinophils > pmns
- No acantholysis
- May see secondary re-epithelialization of the base
- DIF to confirm